











Eyelid Tumors

- Benign tumors of the epidermis
- Malignant tumors of the epidermis
- Glandular and adnexal tumors
- Melanocytic tumors
- Vascular tumors
- Neurogenic tumors
- Lymphoid tumors
- Xanthomatous tumors
- Metastatic tumors
- Lacrimal drainage system tumors

Oncology Service

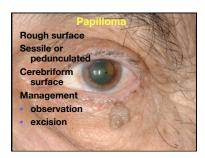

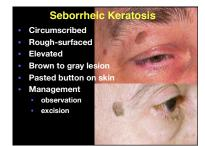

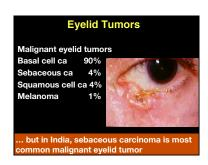

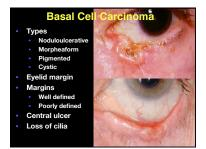

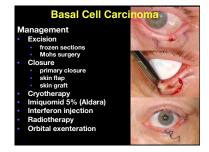

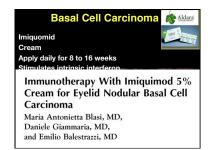

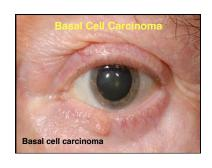

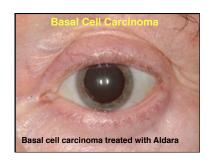

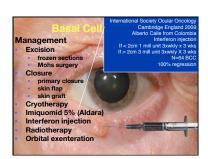

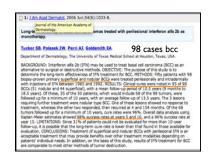

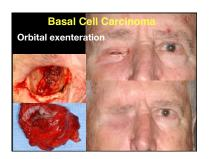

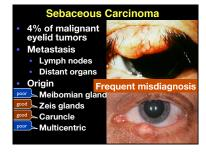

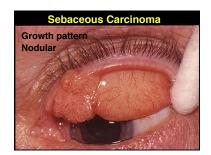

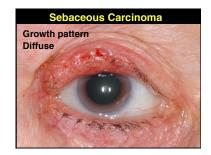

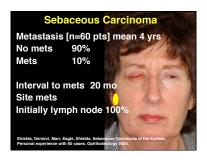

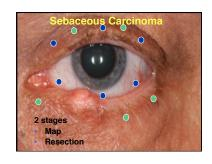

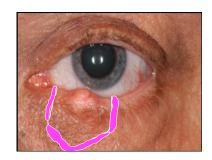

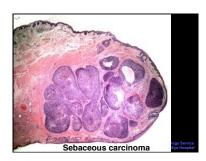

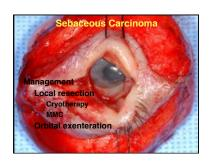

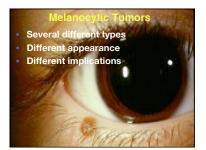

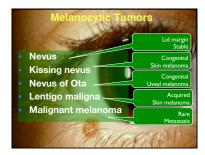

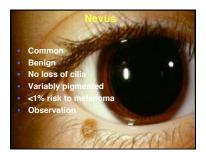

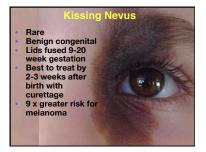

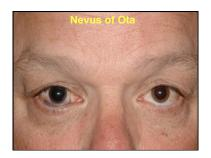

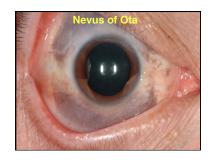

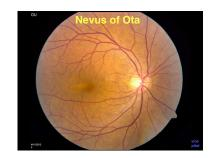

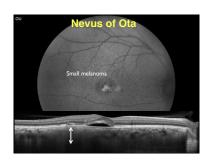

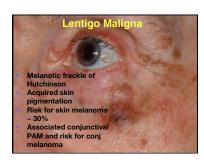

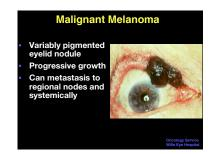

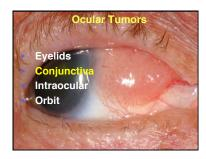

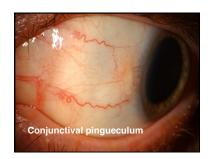

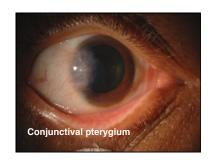

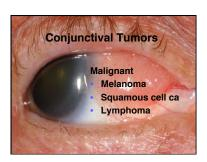

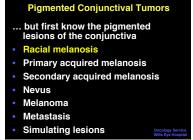

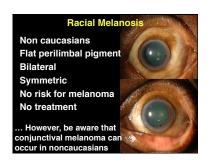

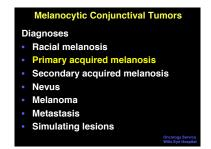

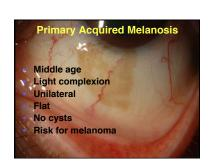



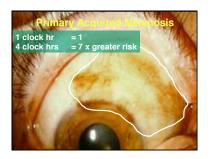

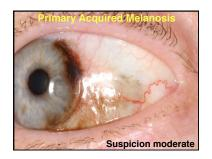

Melanocytic Conjunctival Tumors

Diagnoses

- Racial melanosis
- Primary acquired melanosis
- Secondary acquired melanosis
- Nevus
- Melanoma
- Metastasis
- Simulating lesions

cology Servic

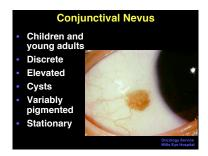

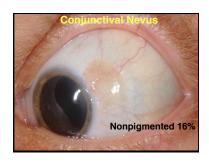

Melanocytic Conjunctival Tumors

Diagnoses

- Racial melanosis
- Primary acquired melanosis
- Secondary acquired melanosis
- Nevus
- Melanoma
- Metastasis
- Simulating lesions

Oncology Servi Wills Eye Hospi



























































































































































































































